This is a provisional PDF only. Copyedited and fully formatted version will be made available soon.



ISSN: 0015-5659

**e-ISSN:** 1644-3284

# Anatomy of parotid gland and it's secretory ducts in sheep

Authors: G. B. Uzun, B. Kamaşak, T. Ulcay, K. Aycan

**DOI:** 10.5603/FM.a2021.0071

Article type: Original article

**Submitted:** 2021-05-05

**Accepted:** 2021-07-01

Published online: 2021-07-21

This article has been peer reviewed and published immediately upon acceptance.

It is an open access article, which means that it can be downloaded, printed, and distributed freely, provided the work is properly cited.

Articles in "Folia Morphologica" are listed in PubMed.

# Anatomy of parotid gland and it's secretory ducts in sheep

G.B. Uzun et al., Anatomy of sheep's parotid gland

G.B. Uzun<sup>1</sup>, B. Kamaşak<sup>2</sup>, T. Ulcay<sup>2</sup>, K. Aycan<sup>2</sup>

<sup>1</sup>Department of Medical Laboratory Services, Vocational School of Health Services, Malatya Turgut Özal University, Malatya, Turkey

<sup>2</sup>Department of Anatomy, Faculty of Medicine, Kırşehir Ahi Evran University, Kırşehir, Turkey

Address for correspondence: B. Kamaşak, R.A., Department of Anatomy, Faculty of Medicine, Kırşehir Ahi Evran University, Kırşehir, Turkey, tel: + 90 545 282 89 02, e-mail: brc1608@hotmail.com

### **Abstract**

**Background:** The parotid gland in sheep ends freely in front of the masseter muscle, and paracondylary section of occipital bone and extends deep until pterygoid extends of sphenoid bone and hyoid bone. The structure of salivary glands in mammals has been thoroughly studied histological and sialografic method. In this study, it was aimed to reveal the detailed anatomic features and race specific differences of the canal system of the parotid glands in Akkaraman sheep by using the corrosion cast technique.

**Materials and methods:** 13 sheep parotid glands from 7 Akkaraman sheep were used in this study. Parotid glands were removed from their places with ducts. Measurements were made with a caliper from back to front, top to bottom and inside to outside. After dissection of the parotid glands, their volumes were measured according to the 'Archimedes principle'. Also, 13 sheep parotid glands were examined using the polyester resin method.

**Results:** In the present study, our average metric results were: length of parotid duct was 10.92±1.027 cm, length of parotid gland was 5.87±1.04 cm, volume of parotid

gland was 12.50±2.48 cm<sup>3</sup>, thickness of parotid gland was 0.75±0.36 cm and width of parotid gland was 4.07±0.43 cm. The average weight of the parotid gland of Akkaraman sheep was identified as 25.3 g. Accesoria parotid gland was not encountered in the current study.

**Conclusions:** It was observed that polyester entered into the parotid duct and filled up until the acinus and made both acinus and secretion ducts well-examined in this study. It was also observed that the parotid gland consisted of lobes and lobules. The average number of lobes was 12. The number of lobules in a lobe varied between 3-16, each lobe consists of an average of 9 lobules. It was found that each lobe has its own lobar duct.

Key words: parotid gland, corrosion, secretory duct

#### INTRODUCTION

The salivary glands play an important role in the ruminants and are classified as major and minor. In ruminants, the major salivary glands are parotid, submandibular, and sublingual, while minor salivary glands are buccal and labial [16, 21]. Their secretion, saliva, is serous and mucous in character, and is produced in large quantities e.g. the amount of saliva secreted during a 24 hour period in sheep; 1-4 litres [6], 6-16 litres [10, 22].

Histologically parotid salivary gland is usually a serous gland in all domestic animals, man and rodents a few mucous cells or adonomeres may be present in carnivores [6, 10, 22].

The parotid gland, the largest salivary gland in sheep, is situated on the masseter muscle along the caudal border of the vertical ramus of the mandible from the zygomatic arch to the angle of the junction of the linguo-facial and maxillary veins and is located at the base of the ear between the back side of ramus mandibulae and transvers process of atlas.

The parotid duct leaves the gland at its ventral and rostral surface, coursing along the ventral and rostral border of the masseter muscle, as it was located between the muscle and the facial vein. It enters the oral cavity and opens into the papilla salivalis opposite to the upper second molar tooth [9, 15, 22].

Human parotid glands are the largest major glands (average weight: 25-30 g) disposed on each side of the head, behind the external auditory canal of the mandible and the skull base. The development of human parotid glands starts from the 5th and 6th week of the intrauterine stage. The main excretory duct of the parotid gland is Stensen's duct, runs through the anterolateral edge of the gland over the masseter muscle, culminating at the buccal mucosa in the upper molar region. Parotid glands are exclusively formed by serous acini [2, 19].

Although the duct of the parotid gland is usually one, it can vary numerically. For example, a 46-year-old man has a double parotid canal on the right side of his face [1, 12, 13]. Sometimes an accessory parotid gland is found anterolaterally to the masseter muscle in humans [5].

The mass of the mandibular and parotid gland was reported to be 9.0 g and 11.0 g, respectively, in sheep [14, 22, 24]. In another study the mass of mandibular and parotid gland in sheep was reported to be  $16.2 \pm 4.6$  g and  $13.5 \pm 2.6$  g [7]. The mean length of the parotid gland of sheep  $6.04 \pm 0.48$  cm and goat  $6.56 \pm 0.361$  cm [18] and  $3.96 \pm 0.26$  cm in dog [11]. Human parotid glands average weight is 25-30 g [19] and 14-28 g [25].

The mean diameter of mandibular and parotid duct were  $1.4\pm0.3$  mm and  $3.1\pm1.0$  mm respectively, in sheep [7]. That the parotid duct measured about  $20\pm0.41$ cm in length and  $0.5\pm0.2$ cm in diameter in Camel (Camelus dromedarius) [15]. Estecondo et al. showed that in Zaedyus pichiy, the submandibular gland consists of two lobes [11].

The parotid gland was irregular rectangular and had five processes. Both the parotid and the mandibular salivary glands could be divided into four segments [15].

The normal sheep mandibular and parotid salivary glands have a multilobular appearance in cadaver heads [7]. Sheep parotid gland made up of four lobes (cranial, middle, caudal and accessory) and the main exceratory duct formed from union of four lobar ducts [20]. Human parotis gland divided into superficial and deep lobes [25]. The duct system of the major salivary glands is starting from the acini, the intercalary duct, the intrabobular duct (striated duct) (secretory tubule), the interlobular duct, the lobular duct, the intralobar duct and the (extretory duct) ductus parotideus, [2, 6, 8, 13, 23].

The structure of salivary glands in mammals has been thoroughly studied histological, histochemical, sialografic method [7, 10, 11, 18, 24].

However there are no study on parotid ductal system in human and other animals with corrosion method. In this study, it was aimed to reveal the detailed anatomic features and race specific differences of the canal system of the parotid glands in Akkaraman sheep by using the corrosion cast technique.

## MATERIALS AND METHODS

Thirteen sheep parotid glands from seven Akkaraman sheep (12-23 months old and 34-45 kg) were used in this study. We used 7 sheep in our study, but since the ducts of one of the parotid glands could not be removed to be examined under a microscope, we expressed it as 13 parotid glands.

Parotid glands were removed from their places with ducts (Fig. 1).

Measurements were made with a caliper from back to front (length), top to bottom (length - height) and inside to outside (thickness). Course of parotid duct and length from the entrance of mouth to the gland were also measured. After dissection of the parotid glands, their volumes were measured according to the 'Archimedes principle'. For this reason, the parotid gland was placed into a measured container filled with physiological saline solution and the volume of the parotid gland was measured by determining the amount of water overflowed from the container. This process was repeated six times and the average was taken as the volume of the gland.

Ten ml physiological saline containing 2% heparin was injected into the parotid duct after cleaning the tissues surrounding the parotid gland. In order to show the duct system of parotid gland, 15 ml of the polyester resin solution was injected into parotid duct with a 120 mm-Hg pressure. Twenty-four hours passed for the solidification of the polyester solution. The parotid gland were put into a 37% HCL solution for 24 hours. Parotid gland tissues that were dissolved were washed under tap water and air-dried. With the use of a stereomicroscope, ducts of parotid gland were dissected with a forceps from the parotid gland [3, 4].

# **RESULTS**

Present findings revealed that parotid gland of the sheep was located on the masseter muscle and settled outside the mandibula. Accessory parotid gland was not encountered in the present study. Parotid duct was separated from the gland at the level of angulus mandibula. It was 2 cm above the inferior margin of mandibula and was extended parallel to this edge on the masseter muscle. After crossing the front edge of the masseter muscle, it was moved on the buccinator muscle. When it reached to upper edge of buccinator muscle, it was opened into the mouth through parotid papilla between the top 3rd premolar and the 1st molar maxillary teeth (Fig. 2).

In the present study, our metric results were shown in Table 1. The average weight of the parotid gland of Akkaraman sheep was identified as 25.3 g.

It was observed that polyester entered into the parotid duct and filled up until the acinus and made both acinus and secretion canals well-examined in this study.

Usually parotid duct was initially formed by the combination of two interlobar duct, then the thickness or diameter of parotid increased with the number canals participating in the formation. Parotid duct by combining lobar ducts coming out of the lobes in the gland (Fig. 3). Every lobe of the parotid gland has a lobar duct, each lobar duct converges each other than parotid duct occurred.

It was also observed that the parotid gland consisted of lobes and lobules. The number of lobes of parotid glands varied from one gland to another. The average number of lobes was 12. The number of lobules in a lobe varied between 3-16, each lobe consists of an average of 9 lobules. It was found that each lobe has its own lobar duct (Fig. 3-6). Secretory pathways were clearly shown in parotid gland in our corrosion cast technique.

In this study, ductal connections of small-diameter ducts and large-diameter ducts are found in seven types (Fig. 7).

## Accordingly:

- 1-23.08% of ducts formed slight curvatures at this connections (Fig. 7; A, C, D),
- 2-7.69% of ducts connected other ducts at a right angle (Fig. 7; B),
- 3-15.38% of ducts connected other duct at different angles (Fig. 7; G, H),
- 4-7.69% of minor ducts connected initially with each other at the same direction, then connected with major ducts (Fig. 7; E),

5-7.69% of minor and major ducts connections usually occurred after the combination of two ducts coming here at different angles (Fig. 7; A).

6-7.69% of minor duct merge into the major ducts at the same angle, which parallels to each other (Fig. 7; F).

7-23.08% of the interlobar ducts exit the lobar duct without curvature, while the others come out with a curvature (Fig. 7; I, J, K). In our study, we did not statistically analyze the ductal connections of the parotid ducts. For this reason, we did not express it as a percentage.

## DISCUSSION

We have examined macroscopically parotid gland, parotid duct and microscopically ductal system of parotis gland in the current study.

The end of the macroscopic examinations of parotid glands, it is located on the lateral surface of the masseter muscle and surrounded back side of this muscle. It goes deep, and directly neighboring ramus mandibula. Above section is closed with the outer ear and paracondylar section is closed of occipital bone caudally. It extends deep until the pterygoid process of the sphenoid bone and the hyoid bone (Fig. 2).

Sometimes an accessory parotid gland found anterolateral to the masseter muscle in human [5] but accessory parotid gland was not encountered in present study in sheep heads.

Some investigation indicated that parotid duct enters the oral cavity opposite to the upper second molar tooth in the sheep [9, 15, 22]. But our study shows parotid duct is open into the mouth through parotid papilla between the top 3rd premolar and the 1st molar maxillary teeth (Fig. 2).

Parotid gland has a parotid duct in animals but double parotid duct was observed in human in the right aspect of the face of a male 46-year-old [1, 12, 13]. Double parotid duct was not found in our study.

In the literature, the mean length of the parotid gland of sheep was  $6.04\pm0.48$  cm and in goat  $6.56\pm0.361$  cm [18] and in dog  $3.96\pm0.26$  cm [11]. In our study, the average length of the parotid gland in sheep was identified as  $5.87\pm1.04$  cm (Table 1).

The length and diameter of the parotid duct in the camel were reported as 20  $\pm$  0.41 cm and 0.5  $\pm$  0.2 cm, respectively (Camelus dromedarius) [15]. The mean diameter

of mandibular and parotid duct were  $1.4\pm0.3$  mm and  $3.1\pm1.0$  mm respectively in sheep [7]. Average length of parotid duct was  $10.92\pm1.027$  cm in our study (Table 1).

The mass of the mandibular and parotid gland was reported to be 9.0 g and 11.0 g respectively in sheep [14, 22, 24]. In another study the mass of mandibular and parotid gland in sheep was reported to be  $16.2 \pm 4.6$  g and  $13.5 \pm 2.6$  g respectively [7]. Human parotid glands average weight was reported as 14-30 g [19, 25]. The average weight of the parotid gland of Akkaraman sheep was identified as 25.3 g in the current study (Table 1).

In our study, some parameters of the parotid gland, such as volume, thickness and width, which were not previously reported in the literature, were also measured. We were found the average volume of the gland as  $12.50\pm2.48~\text{cm}^3$ , the average thickness as  $0.75\pm0.36~\text{cm}$  and the average width as  $4.07\pm0.43~\text{cm}$  (Table 1).

Parotid gland consists of lobes and lobules. The number of lobes of the parotid glands can vary from one gland to another. The number of lobes in the parotid gland is related to the number of ducts [17], and some studies have shown that the mandibular gland consists of two lobes [11]. Both parotid and mandibular salivary glands can be divided into four sections [15]. While sheep mandibular and parotid salivary glands have a multilobular appearance [7], the human parotid gland is divided into superficial and deep lobes [25]. The sheep parotid gland consists of four lobes: cranial, middle, caudal and accessory [20]. The present study showed that the parotid duct is divided into lobar ducts and each lobar duct represents one lobe, and in this context, the average number of lobes in the parotid gland is 12. Also lobar duct is divided into lobular ducts, each lobe consists of an average of 9 lobules (Fig. 3-6). We believe that our research will be useful in studies on the ductal system of the parotid gland.

#### CONCLUSIONS

The structure of the salivary glands in mammals has been studied in depth by histological, histochemical, sialographic method. Polyester injection and corrosion method shows the ductal anatomy of the salivary glands very well. However, there is no study about the corrosion method and parotid ductal system in mammals. Therefore, this study was conducted to define the histological and anatomical features of the adult sheep parotid acini and ductal system in this method. In this study, it was observed that

the polyester entered the parotid duct and filled up to the acini and examined both the acinus and secretion channels well.

#### REFERENCES

- 1. Aktan ZA, Bilge O, Pınar YA, et al. Duplication of the parotid duct: a previously unreported anomaly. Surg. Radiol. Anat. 2001; 23 (5): 353-354. Doi: 10.1007/s00276-001-0353-y.
- 2. Amano O, Mizobe K, Bando Y, et al. Anatomy and Histology of Rodent and Human Major Salivary Glands. Acta Histochem Cytochem. 2012; 45 (5): 241-250. Doi:10.1267/ahc.12013
- 3. Aycan K, Bilge A. Plastik enjeksiyon ve korozyon metodu ile vasküler sistem anatomisinin araştırılması. Erciyes Üniv. Tıp Fak. Dergisi. 1984; 6: 545-552
- 4. Aycan K, Ulcay T, Kamaşak B. The morphology of the afferent and efferent domain of the sheep glomerulus. Folia Morphol. 2020. Online ahead of print. In press. Doi: 10.5603/FM.a2020.0124.
- 5. Bahadır O, Bektas D, Caylan R, et al. Sialolithiasis of an accessory parotid gland. Annals of Otology, Rhinology & Laryngology. 2004; 113 (1): 52-54. Doi: 10.1177/000348940411300112
- Banks JW. Applied Veterinary Histology. 2nd ed, Williams and Wilkins, Baltimore 1986: 417-418.
- 7. Dehghani SN, Tadjalli M, Masoumzadeh MH. Sialography of sheep parotid and mandibular salivary glands. Res Vet Sci. 2000; 68 (1): 3-7.Doi:10.1053/rvsc.1999.0318.
- 8. Dellmann HD, Brown EM. Textbook of veterinary histology. 2nd ed, Lea Febiger, Philadelphia 1981.
- 9. Dursun N. Veteriner Anatomi. Medisan Yayınevi, Ankara 2006; 31-35.
- 10. Elewa YH, Bareedy MH, Abuel-Atta AA, et al. Structural characteristics of goat (Capra hircus) parotid salivary glands. Japanese Journal of Veterinary Research. 2010; 58 (2): 121-135.
- 11. Estecondo S, Codon SM, Casanave EB. Histological study of the salivary glands in Zaedyus pichiy (Mammalia, Xenarthra, Dasypodidae). Int. J. Morphol. 2005; 23: 19-24. Doi: 10.4067/S0717-95022005000100004
- 12. Fernandes ACS, Lima RG, Rossi MA, et al. Parotid gland with double duct: An anatomic variation description. Int. J. Morphol. 2009; 27 (1): 129-132. Doi: 10.4067/S0717-95022009000100023.
- 13. Gartner PL. Essentials of Oral Histology and Embryology. 3nd ed, Jen House, publishing company, Baltimore 1999: 127-135.
- 14. Getty R. Sisson and Grossman's the anatomy of domestic animals. 5th ed, WB Saunders Co, Philadelphia 1975: 872-874.
- 15. Hamdy MR, Nora AS. Parotid and Mandibular Salivary Glands Segmentation of the One Humped Dromedary Camel (Camelus dromedarius). International Journal of Advanced Research in Biological Sciences. 2017; 4 (11)32-41. Doi: 10.22192/ijarbs
- 16. Kimura J, Habata I, Endo H, et al. Histochemistry of complex carbohydrate in the major salivary glands of Hoary Bambo rats (Rhizomys purinosus). Anat. Histol. Embryol. 1998; 27: 147-153.
- 17. Mahdi S, Khojasteh B, Delashoub M. Microscopic anatomy of the parotid and submandibular salivary glands in European hamster (Cricetus cricetus L.) International Research Journal of Applied and Basic Sciences. 2012; 3 (7): 1544-1548.
- 18. Miyazaki T, Tatsukawa S, Kitamura H, et al. Morphological and functional changes of the rat parotid glandular cells by clipping and reopening the parotid duct, using HAM8 antibody. Anat Sci Int. 2008; 83 (2): 89-95. Doi: 10.1111/j.1447 073X.2007.00211.x.
- 19. Paula F, Teshima THN, Hsieh R, et al. Overwiev of human salivary glands: Highlights of morphology and developing processes. The Anatomical record. 2017; 300 (7): 1180-1188. Doi: 10.1002/ar.23569.
- 20. Simawy MSH, Mahdi AA. Radiological comparative study of the mandibular salivary gland between adult male gazelle (subgutturosa) and sheep (awassi). Bas. J. Vet. Res. 2019; 18 (1): 122-133.
- 21. Singh AD, Jain RK, Pawan K. Topographic anatomy of buccal and labial glands in sheep. Haryana Vet. 2011; 50: 30-32.
- 22. Singh AD, Sasan JS, John MA, et al. Gross and Microscopic Characterization of the Parotid Salivary Gland of Sheep. Indian Vet. J. 2015; 92 (1): 61-63.

- 23. Stevens A, Lowe SJ. Human Histology. 2nd ed, Mosby, Nottingham 1997: 188-189.
- 24. Tadjalli M, Dehghani SN, Basiri M. Sialography in dog: normal appearance. Veterinarski Arhiv. 2004; 74 (3): 225-233.
- 25. Williams PL, Warwick R, Dyson M. Bannister LH. Gray's Anatomy. 38th ed, Churchill Lvingtone, Newyork 1995: 1690-1691.

**Table 1.** Measurement values of parotid glands in Akkaraman sheep

	Right parotid gland		Left parotid gland		Min-	Total
Parameters					Max	Mean±SD
	Mean	SD	Mean	SD		
Length of parotid	6.0	0.2	5.7	1.7	4.5-7.0	5.87 ±1.04
gland (cm)						
Thickness of	0.9	0.4	0.5	0.7	0.5-1.30	0.75 ±0.36
Parotid gland (cm)						
Width of Parotid	4.4	0.1	3.7	0.3	3.50-4.50	4.07 ±0.43
gland (cm)						
Volume of	14.5	0.7	10.5	1.4	9.50-15	12.50±2.48
parotid gland						
(cm <sup>3</sup> )						
Length parotid	11.75	0.35	10.1	0.5	9.70-12	10.92±1.02
duct (cm)						7

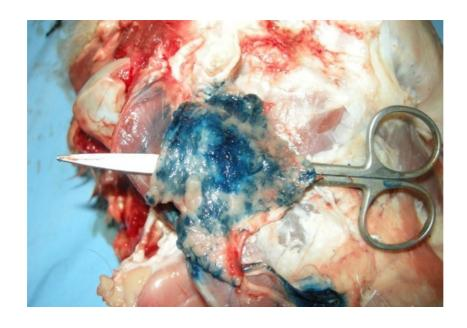

**Figure 1.** Head of sheep: 1-External ear canal, 2-Occipital condyl, 3-Parotid gland, 4-Parotid duct, 5-Massetter muscle.

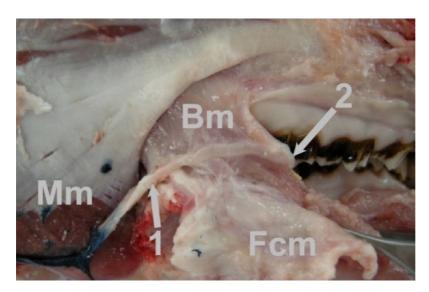

**Figure 2.** The course of parotid duct. 1-Ductus parotideus, 2-Papilla parotidea, Mm: Masseter muscle, Bm: Buccinator muscle, Fcm: Facial muscle.

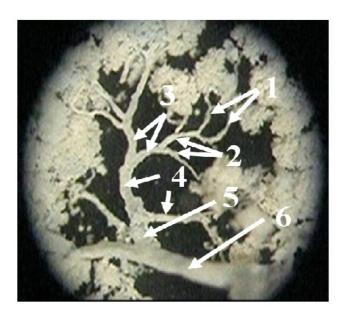

**Figure 3.** Duct of a lobe and lobules in the parotid gland. 1-Intralobular duct, (Streted duct), 2-Interlobular duct, 3-Lobular duct, 4-Intralobar duct, 5-lobar duct, 6- Excretory duct (Parotid duct)



**Figure 4.** Structure of a parotid gland. 1-Lobule, 2-Interlobular duct, 3-Lobe, 4-Parotid duct

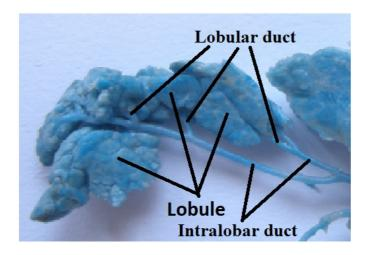

**Figure 5.** Lobules of a lobe in parotid gland.



**Figure 6.** Lobar duct (1-17), Excretory duct (Parotid duct) in parotid gland.

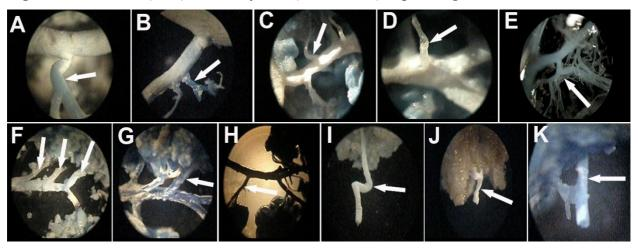

**Figure 7.** Connections of ductus of parotid gland in sheep. A, B, C, D, E, F, G, H, I, J, K